HISTOPATHOLOGICAL EFFECT ON THE HEPATOPANCREAS OF *LYMNEA LUTEOLA* (GASTOPODA) INFECTED WITH CERTAIN LARVAL TREMATODES.

B.S. Pagar, S.J. Pawar

Department of Zoology, Arts, Commerce and Science college.Kalwan, Nashik (M.S.) India.

Affiliated to Savitribai Phule Pune University, Pune (Maharashtra)

*(Correspondence: E-mail : bhausahebpagar66@gmail.com)

ABSTRACT:

Histopathological observations were made on infected and non-infected hepatopancreas of snail, *Lymnea luteola*. Infected hepatopancreas either with rediae of cercaria microcaeca (Distome) revealed basically histopathological abnormalities showing the presence of reduced amount of acid mucopolysaccharide. Alteration either histological or histochemical in infected hepatopancreas are associated with the type of size of trematode larvae and degree of parasitism and these were greater in hepotopancreas infected with rediae than in sporocysts.

Keywords:_Histopathology, hepatopancreas, Lymnea luteola, cercaria, microcaeca.

INTRODUCTION:

The study of parasites and their relationship to the host requires a multidimensional approach in order to understand the nature of parasitism and the to pathological effect on the hosts, resulting in tissue damages and the pathological changes in the snails *Lymnea luteola* becomes thin and ballooning, gigahtism of the hosts thick shell (wesenberg-Lund, (1934); Rothschild 1936;Wilson and Dension, 1980; Bedse, 1986)

Histopathological changes in mollusks associated with larval trematode infections have been described by several worker. (cheng and snyder1962; Porter 1967; southgate 1970; Moore and Halton

1973; Mohandas 1974;karyakarte and Yadav 1976. Manohar and rao 1977.) Further histochemical changes in parasitized digestive glands have also been investigated (James and Bowers 1967; southgate 1970;Reder, 1971;Dennis et. el 1974; Anteson and William, 1975;Bedse, 1986;Hyalij 1988;Basch, 1991;Huxham et.al1995.Gorbushin and Levakin ,1999,Snyder, 2004; Khalil, 2002; Johnson and clayton, 2003; Criscione and Bloun, 2004; and Pough et.al., 2005).

In the present study, besides histopathology of the snail tissues, the histochemical result for are more in non-infected snails, are present in acid mucopolysaccharide large quantities. The amount is fairly less in lightly infected hepatopancreas.

MATERIALS AND METHOD:

The snails, *Lymnea luteola* were collected from freshwater habitats of chankapur dam in Nashik district, Maharahstra. For histopathological localization of the acid mucopolysaccharide methods were by Axmanner (1947) and Bonhag, 1955 for histopathogical protein, were those by Bensley and Gersh, (1933) localization paraffin sections were cut at 7 µm while frozen sections were cut at 10µm.

RESULT AND DISCUSSION:

Of 922 Lymnea luteola, 207 species were infected with cercaria microcaeca. The reduction in the quantities of acid mucopolysaccharide is noted by various authors in different snails. krishna and Simha (1977) reported that the degree of depletion of 'is direct correlated with the degree of infection in Lymnea luteola with furcocercous cercaria. Depletion of host, there w acid mucopolysaccharide as an increase of the same in the developing parasites. The histochemical results for acid mucopolysaccharide are more or less same in the hepatopancraes of the snail. In non-infected snails, acid mucopolysaccharide are present in large quantities. The amount is fairly less in lightly infected hepatopancreas. when the infection is at its maximum only traces of acid mucopolysaccharide are observed. It is noted here that the developing stages of cercariae and also the cercariae show the presence of considerable quantity of acid mucopolysaccharide.

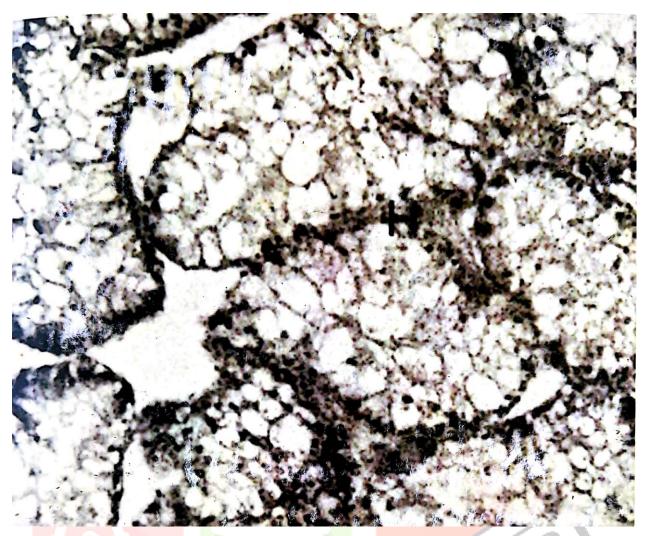

Figure 1.1 Section of non-infected hepatopancreas of Lymnea luteola showing the

presence of acid Mucopolysaccharide (Alcian blue) X 400.

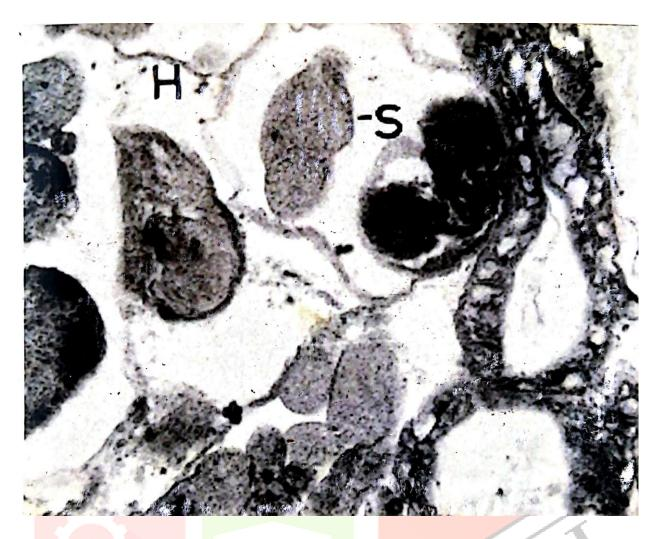

Figure 1.2 Section of hepatopancreas of Lymnea luteola infected with Cercaria

Microcaeca n.sp. showing the presence of reduced amount of acid

Mucopolysaccharide (Alcian blue) X 400

H: Hepatopancreas

S: Sporocyst

CONCLUSION:

The present study has shown histochemical observation in *Lymnea luteola* infected with crecaria, microcaeca that the presence of acid mucopolysaccharide ,the Alcian blue test and Millions reaction was strongly positive in hepatopancreas of non-infected snails fig-1.2 &1.2. The intensity of the staining reaction showed the presence of large quantities of acid mucopolysaccharide .The lightly infected hepatopancreas of snail with cercaria microcaeca were slightly positive for and moderately positive for Alcian blue indicating presence of only traces of acid mucopolysaccharide fig: 1.1& 1.2. It is noted that depletion of host acid mucopolysaccharide , there was an increase of the same in the developing parasites. Germ balls developing within the sporocyst have acid mucopolysaccharide in their bodies. Fully developed cercariae had large deposits of acid mucopolysaccharide in their bodies. Fully developed cercariae had large deposits of acid mucopolysaccharide in their bodies. Fully developed cercariae had large deposits of acid mucopolysaccharide in their bodies. Fully developed cercariae had large deposits of acid mucopolysaccharide in their bodies. Fully developed cercariae had large deposits of acid mucopolysaccharide in their bodies. Fully developed cercariae had large deposits of acid mucopolysaccharide in their bodies. Fully developed cercariae had large deposits of acid mucopolysaccharide in their body wall of sporocysts. stored protein in the body wall of sporocyst have been reported by Ginetsinskaya (1960) and Gilbertsen, D.E. (1967)James and Bowers(1967)Krishna(1979).

ACKNOWLEDGEMENT

The author is thankful to Research guide; Principal Dr. A.D. Mohekar, S.M.D.M. College, Kallam, Dist-Osmanabad, and Principal Dr. Sau. U.R. Shinde, Arts Commerce and Science College, Kalwan, for promoting research.

REFERENCES:

- Anteson, R.K. and Williams, J.F. (1975): Selective depletion of haemolymph proteins of Biomphalaria glabrata infected with Schistosoma mansoni. J. Parasit., 61(1): 149-151, (W.L. 26643).
- Axmann, M.C. (1947): Morphological studies on glycogen deposition in schistosomes and other flukes, J. Morph., 80: 321-344 (W.L. 26505).
- Basch P.F. (1991): Schistosome: Development reproduction and host relations. Oxford University Press, p. 248.

- Bedse, Y.D. (1986): Studies on host parasite relationship between larval trematodes and their intermediate host. Ph.D. Thesis, Dr. Babasaheb Ambedkar Marathwada University, Aurangabad
- Bensley R.R,Gersh I (1983); Studies on cell structure by the freezing-drying method. Vol 57, issue 3, pp 205-215.
- Bonhag,1955; Histochemical studies of ovarian nurse tissues and oocytes of the milkweed bug, oncopeltus fasciatus (dallas) I. Cytology, nucleic acids, and carbohydrates. Vol 96, issue 3; pp 381-439.
- Cheng, T.C. (1963): Biochemical requirements of larval trematodes. Ann. N.Y. Acad. Sci., 113: 289-321.
- Cheng, T.C. and Snyder, R.W.Jr. (1962): Studies on host-parasite relationship between larval trematodes and their hosts-1. A review 2. The utilization of the host's glycogen by the intramolluscan larvae of Glypthelmins pennsylvaniensis (Cheng) and associated phenomena. Trans. Am. Microsc. Soc., 81(3): 209-228, (W.L. 53554).
- Criscione C., Blouin M. (2004): Life cycle shape. Parasite evolution comparative population genetics of Salmon trematodes. Evolution, 58: 198-202.
- Dennis, E.M., Sharp, M. and Douglas R. (1974): Carbohydrate reserves and phosphatase activity in the molluscan trematode relationships of Mytilus edulis and Proctoces maculatus (Looss, 1901) Odhner, 1911. J. Helminth., 48: 1-14.
- Gilbertson, D. E (1967): A study of the proteins and amino acids of the haemolymph of infected and uninfected Scchistosome vector snails. Diss. Abstr., 27(9): 33-36, (W. L. 17024).
- Ginetsinskaya, T.A. (1960): Glycogen in cercariae and its biological significance (Abstract). Tezisi Doki Nauchnoi Konf. Vses Obhshch Gelm., Moscow, December 15-20, p. 31.
- Gorbushin and Levakin (1999): The effect of trematode parthenitae on the growth of Onaba aculeus, Littorina sarabilis and L. obtusata. J. Mar. Biol. Ass. U.K., 79: 273-279.
- Huxham, M., Raffacelli D.S., Pikke A. (1995): The effect of larval trematodes on the growth and burrowing behaviour of hydrobia ulvae (Gastropoda: Prosobranchia in the Vithan estuary, North-east Scotland. Journal of Experimental Marine Biology and Ecology, 185: 1-17.
- Hyalij, M.T. (1988): Studies on larval digenea. Ph.D. Thesis, Dr. Babasaheb Ambedkar Marathwada University, Aurangabad.

- James, B.L. and Bowers, E.A. (1967). The effects of parasitism by the daughter sporocyst of Cercaria bucephalopsis haimaena Lacaze-Duthier, 1854. On the digestive tubules of the cockle Cardium edule (L.). Ibid., 57(1): 67-77.
- James, B.L. and Bowers, E.A. (1967a). Histochemical observations on the occurrence of carbohydrates, lipid and enzymes in the daughter sporocysts of C. bucephalopsis. Parasitology, 57(1): 79-80.
- Johnson K.P., Clayton D.H. (2003): Co-evolutionary history of ecological replicates comparing phylogenies of wing and body lice to columbiform hosts. In: page KDM editor. Tangled trees, phylogeny co-speciation and co-evolution, Chicago. University of Chicago Press, pp. 262-286.
- Karyakarte, P.P. and Yadav, B.B. (1976): Histochemical observation on the effect of amphistome larvae on the glycogen deposition in the hepatopancreas of Indoplanorbis exustus.
 Marathwada University Journal (Science), 15(8): 97-99 (Suppl.).
- Khalil, L.F. (2002): Schistosomutoidea. In: Gibson D.I., Jonesaa, Bray R.A., edited, Key to the Trematoda. Wellingford CABI Publishers, pp. 419-432.
- Krishna, G.V.R. (1979): Studies on some Histochemical, Physiological and Ecological aspects of Host-Parasite relationship of larval trematode, Ph.D. Thesis – Osmania University, Hyderabad.
- Krishna, G.V.R. and Simha, S.S., (1977): Effects of parasitism on the carbohydrate reserves of freshwater snail Lymnea luteola. Comp. Phys. Ecol., 2(4): 242-244 (En.).
- Lal, M.B. and Premvati, G. (1955): Studies in histopathology changes induced by larval monostome in the digestive gland of the snail, Melanoides tuberculatus (Muller). Proc. Indian Acad. Sci. Sec. B., No. 2: 193-1299.
- Manohar, L. and Rao, P.V. (1977): Physiological response to parasitism: Part III. In vitro glucogenesis in the pedal muscle of the snail, Lymnea luteola Lamarck. Indian Journal of Experimental Biology, 15(4): 268-270.
- Mohandas, A. (1974): The pathological effect of larval trematodes on the digestive gland of four species of gastropoda Folia parasitologica,
- Moore, M.N. and Halton, D.W. (1973): Histochemical changes in the digestive gland of Lymnea truncatula infected with Fasciola hepatica. Z. Parasitkde, 43(10): 1-16.

- Porter, C.A. (1970): The effect of Parasitism by the trematode Plagioporus virens on the digestive gland of its snail host, Flumenicola virens, Proc. Helminth. Soc. Wash., 37(1): 39-44 (W.L. 39234).
- Pough, F.H., Jains C.M., Heiser J.B. (2005): Vertebrate life. 7th edition, Upper Saddle River (New Jersey) Prentice Hall, p. 752.
- Reader, T.A. (1971): Histochemical observations on carbohydrates, lipids and enzymes in digenean parasites and host tissues of Bithynia tentaculata. Parasitology, 63(1): 125-136.
- Rothschild, M. (1936): Gigantism and variation in Peringia ulvae Pennant, 1777, caused by infection with larval trematodes, Journ. Mar. Biol. Assoc., U.K., 30: 537-546 (W.L. 26381).
- Rothschild, M. (1941): The effect of trematode parasites on the growth of Littorina peritoides (L.). Jour. Mar. Biol. Assoc., U.K., 25: 69-80 (W.L. 26381).
- Snyder, S.D. (2004): Physiology and paraphyly among tetrapod blood flukes (Digenea, Schistomaridae and Sporchiidae). Int. J. Parastiol., 34: 1385-1392.
- Southgate, V.R. (1970): Observation on the effect of the rediae of Fasciola hepatica on the lipid composition of the hepatopancreas of Lymnea truncatula, Parasitology, 61(2): 293-299 (W.L. 37153).
- Wesenberg-Lund, C. (1934): Contributions to the development of the Trematoda Digenea Part II. The biology of freshwater cercariae in Danish fresh water, D. Kgl. Dansk. Vidensk. Selsk Skriftor, Naturw. Math. Afd. Raekke 9(5): 1-223.
- Wilson, R.A. and Denison, J. (1980): Parasitic castration and gigantism of Lymnea truncatala infected with the larval stages of Fastola hepatica. J.Z. Parasitkde, 61(2): 109-119 (W.L. 58762).