

DENTAL RADIOGRAPHY

Jasjot Singh
Research Scholar

Abstract

Dental radiography plays a critical part in clinical diagnosis, treatment and surgery. As of late, endeavours have been made on creating mechanized dental X-ray picture examination frameworks for clinical uses. At the point when radiography is connected in the facility for caries discovery, the suggested strategy is bitewing projection. The point of this exploration is to give confirmation to (1) ideal bitewing recording for singular examinations and clinical trials, (2) favourable circumstances and inconveniences of computerized receptors for bitewing examinations, (3) the demonstrative results and constraints of bitewing radiography, and (4) PC robotized recognition of caries. In our examination paper, we show the datasets, strategies and after effects of the test and set out the standards for future employments of this benchmark. The principle commitments of the test incorporate the formation of the dental life systems information archive of bitewing radiographs, the making of the anatomical variation from the norm classification information vault of cephalometric radiographs, and the meaning of goal quantitative assessment for correlation and positioning of the calculations.

Keywords: - Bitewing, Dental Caries, Image Processing.

Introduction

[1]Our understanding of the caries procedure has kept on progressing, with most by far of proof supporting a dynamic procedure which is influenced by various modifiers tending to push the mineral harmony toward some path, i.e. towards remineralisation or demineralisation. 1 All of these cooperations are occurring in the complex biofilm overlaying the tooth surface which contains the pellicle and also the oral microflora of the plaque. 2 The modifiers of this framework are notable and are abridged in Table 1 with Fig. 1 displaying a review of the progression of the caries procedure. 2 With this more prominent comprehension of the ailment, comes a chance to advance 'safeguard' treatments that energize the remineralisation of non cavities sores bringing about idle sores and the protection of tooth structure, capacity and style. [2]Integral to this vision is the capacity to identify caries injuries at a beginning time and accurately evaluate the level of mineral misfortune, guaranteeing that the right intercession is prompted.

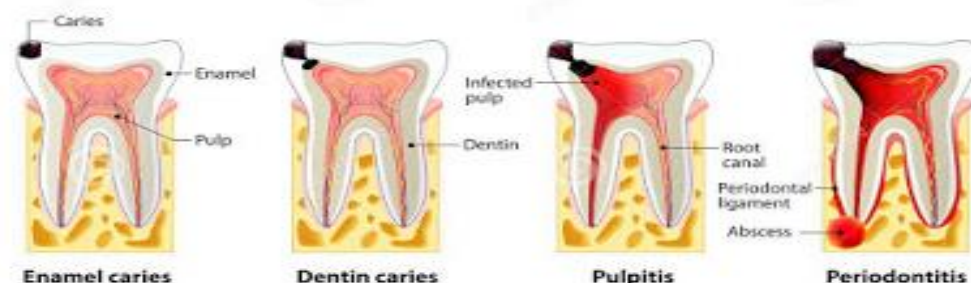

Figure 1: The stages of caries development

[3]The inability to distinguish early caries, departing those discernible just at the profound lacquer, or cavitated organize has brought about poor outcomes and results for remineralisation treatments. A scope of new location frameworks have been produced and are either at present accessible to experts or will in a matter of seconds be made so. It is a urgent qualification that the frameworks portrayed inside this audit are accurately named caries recognition frameworks, as opposed to indicative frameworks. Finding is a choice procedure that rests with the clinician and is educated by, at first, discovery of an injury and ought to be trailed by an appraisal of the patient's caries chance which may incorporate the quantity of new caries sores, past caries encounter, eating routine, nearness or nonattendance of positive or horrible changing elements (salivary stream, mutans streptococci checks, oral cleanliness) and subjective parts of the sickness, for example, shading and anatomical area. 5 These discovery frameworks are hence gone for increasing the analytic procedure by encouraging either prior identification of the ailment or empowering it to be measured in a goal way. Visual examination, the most universal caries discovery framework, is subjective. Evaluation of highlights, for example, shading and surface are subjective in nature.[4] These appraisals give some data on the seriousness of the sickness however miss the mark concerning genuine measurement. 6 They are likewise constrained in their recognition edge and their capacity to distinguish early, non cavitated injuries limited to veneer is poor. It is this capacity to evaluate and additionally recognize sores prior that the novel demonstrative frameworks offer to the clinician.[5]

Risk and modifying factors for dental caries

Primary risk factors

Saliva

1. Ability of minor salivary glands to produce saliva
2. Consistency of unstimulated (resting) saliva
3. pH of unstimulated saliva
4. Stimulated salivary flow rate
5. Buffering capacity of stimulated saliva

Diet

6. Number of sugar exposures per day
7. Number of acid exposures per day

Fluoride

8. Past and current exposure

Oral Biofilm

9. Differential staining
10. Composition
11. Activity

Modifying factors

12. Past and current dental status
13. Past and current medical status
14. Compliance with oral hygiene and dietary advice
15. Lifestyle

16. Socioeconomic status

[6]Early discovery and start of treatment for dental caries is the best methods for guaranteeing determination of the condition and its sequelae. The point of this examination was to think about the adequacy of clinical and radiographic (utilizing bitewing radiograph) strategies for caries conclusion. They were clinically analyzed for the nearness of dental caries utilizing the WHO criteria. Left and right bitewing radiographs were taken after the clinical examination to distinguish dental caries. Clinical examination found extra 4 occlusal caries (beginning caries) that were not analyzed radiographically and radiographic examination uncovered extra 20 approximal surface caries that were not obvious clinically in deciduous teeth. In perpetual teeth, 3 extra occlusal caries were analyzed clinically while just single extra approximal caries was analyzed radiographically. [7]These perceptions uncovered the extra symptomatic benefit of bitewing radiograph in the analysis of approximal caries in youngsters and the significance of clinical examinations in conclusion of early occlusal caries (nascent caries) which are hard to see on dental radiographs. In perspective of these discoveries, the utilization of bitewing radiographs joined with cautious clinical examination will be of incredible preferred standpoint in early recognition of caries in kids.[8]

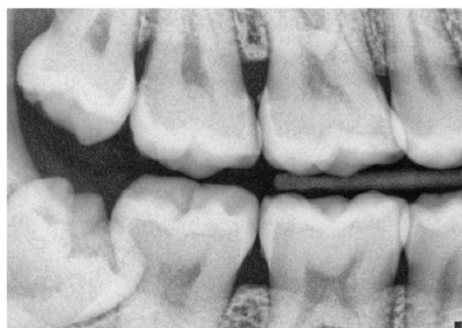

Right Bitewing

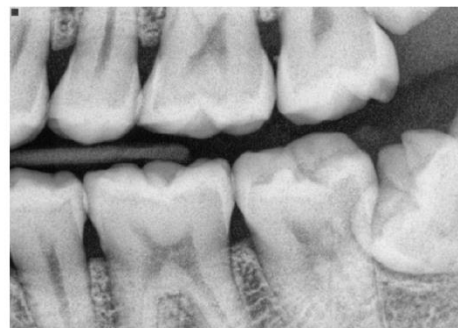

Left Bitewing

Figure 2: Bitewing dental X-rays

[9]The discovery of various injuries in its underlying phases of improvement is imperative to keep the occurrence of cavitation. Visual examination and testing of suspect sores are helpful for recognizing occlusion caries, however accomplish no pick up of sensitivity and might cause irreversible tooth harm. However, chomp wing radiography recognizes early approximate sores superior to clinical examination and testing the injury; a few curios, for example, cervical burnout may prompt misdiagnosis by impersonating the proximal carious injuries. [10]For that reason, the demonstrative execution of nibble wing radiography contrasts in the identification of carious injuries relying upon the site of the teeth. Despite the fact that early approximate caries that happen inside the lacquer layer can be distinguished unmistakably, chomp wing radiography isn't useful for early determination of occlusion caries in light of superimposition of finish layer. [11]In spite of the fact that chomp wing radiographs are exceptionally helpful in the conclusion of cavitated approximate caries, it involves utilization of ionizing radiation, which isn't appropriate for pregnant ladies and youngsters. Also, specialists must be knowledgeable to play out the radiologic strategy for chomp wing radiograph for counteracting superfluous radiation presentation. [12]The FOTI is a snappy and economical technique that can improve visual examination of all tooth surfaces. But accomplishment of this strategy relies upon adjustment and change made by the specialist.

[13]There are three principle sorts of dental X-beams to play out the dental caries recognition what's more, different infections:

The all panoramic dental X-beam:[14] Panoramic X-beams demonstrate an expansive perspective of the jaws, teeth, sinuses, nasal territory, and temporomandibular (jaw) joints. These X-beams do demonstrate issues, for example, affected teeth, bone variations from the norm, pimples, strong developments (tumors), diseases, cracks and dental caries.

The bitewing dental X-beam: [15]Bitewing X-beams demonstrate the upper and lower back teeth and how the teeth touch each other in a solitary view. These X-beams are used to check for rot between the teeth and to indicate how well the upper what's more, bring down teeth line up. They likewise demonstrate bone misfortune when serious gum sickness or, then again a dental disease is available.

Periapical X-beams: [16]Periapical X-beams demonstrate the whole tooth, from the uncovered crown to the finish of the root and the bones that help the tooth. These X-beams are utilized to discover dental issues beneath the gum line or in the jaw, such as affected teeth, abscesses, sores, tumors, and bone changes connected to a few maladies.

Main Goal

The principle objective of the work exhibited is to recognize dental caries in all encompassing dental X-beam pictures. In view of the all encompassing info X-beams, our proposition is to stamp tainted teeth display in the picture.

Motivation

The principle inspiration for this examination work is the way that is incorporated into a zone of awesome enthusiasm to mainstream researchers. Progressively the PC vision is turned into a piece of our day by day life, regardless of whether for security reasons with respect to reasons of relaxation. The other real inspiration is this is an imaginative work on the grounds that there isn't a total contextual analysis in the writing as depicted in this record. In writing there is just a portion of the means we actualized in our work. This work will be conceivable to mainstream researchers to be a reason for different strategies or to the change of our strategy. Which strategy concerns the recognition of dental caries in the all encompassing X-beam pictures.

Computer Vision

[17]PC vision is the science and innovation that compare to the vision of machines. As a logical aspect, PC vision is the procedure to get data from pictures by building a manufactured framework. This pictures information can be exhibited to the framework in many structures, the most well known perspectives from a solitary camera, video arrangement, sees from numerous cameras, or multi-dimensional information from a therapeutic scanner. [18], [19]The established issue in PC vision is that of deciding if the picture information contains some particular protest, highlight, or action. This undertaking can regularly be tackled vigorously and without effort by a human, yet is as yet not tastefully explained in PC vision for the general case: discretionary questions in self-assertive circumstances. The existing techniques for managing this issue can, best case scenario tackle it just for particular objects, for example, basic geometric items, human faces, printed or manually written characters, or vehicles, and in particular circumstances, ordinarily portrayed regarding very much characterized brightening, foundation, and stance of the question in respect to the camera in. There is an assortment of acknowledgment issue, for example,

1. **Recognition:** This issue comprises in the acknowledgment of articles that were pre-indicated or learned by the framework.

2. **Identification:** As the name recommends the principle objective in this issue is to identify individuals, recognize people, this can be satisfy by the utilization of the individual face, fingertips, teeth shape, and so forth.
3. **Detection:** Our work fits in this acknowledgment issue, on the grounds that the principle objective is to recognize, in the picture, areas containing dental caries. For this situation the purpose of catching the pictures, is effectively restricted for location of dental caries.

The association of a PC vision framework is very application subordinate. A few frameworks are remain solitary applications which unravel a particular estimation or recognition issue, while other constitute a sub-arrangement of a bigger outline which, for case, likewise contains sub-frameworks for control of mechanical actuators, arranging, data databases, man-machine interfaces, and so on. The particular usage of a PC vision framework additionally relies upon if its usefulness is pre-indicated or on the off chance that some piece of it can be learned or changed amid operation. There are, be that as it may, average capacities which are found in numerous PC vision frameworks:

1. **Picture Acquisition:** [20], [21]An advanced picture is created by one or a few picture sensors, which, other than different sorts of light-delicate cameras, incorporate range sensors, tomography gadgets, radar, ultra-sonic cameras, and so forth. Contingent upon the kind of sensor, the subsequent picture information is a common 2D picture, a 3D volume, or a picture succession. The pixel esteems regularly compare to light power in one or a few ghastly groups (dim pictures or shading pictures), yet can likewise be identified with different physical measures, for example, profundity, ingestion or reflectance of sonic or electromagnetic waves, or atomic attractive reverberation.
2. **Pre-Processing:** [22], [23]This stage is perform before a PC vision technique can be connected to picture information keeping in mind the end goal to remove some particular data, it is typically important to process the information so as to guarantee that it fulfills certain presumptions inferred by the technique. For instance commotion lessening in request to guarantee that isn't acquaint false data with the framework, differentiate improvement to guarantee that applicable data can be identified and scale- space portrayal to increment important data in proper scales. Median filter is used to achieve this step.
3. **Highlight Extraction:** [24], [25]Image highlights at different levels of many-sided quality are extracted from the picture information. There are two sorts of highlight extraction, the low-level that relates to the essential highlights that can be removed consequently from a picture with no shape data. Furthermore, the abnormal state highlight extraction concerns discovering shapes in PC pictures.
4. **Identification / Division:** [26]In PC vision, division alludes to the procedure of dividing a computerized picture into different portions (sets of pixels) . The objective of division is to disentangle and / or, on the other hand change the portrayal of a picture into something that is more significant and less demanding to examine. Picture division is commonly used to find articles and limits (lines, bends, and so forth.) in pictures. All the more unequivocally, picture division is the procedure of appointing a name to each pixel in a picture to such an extent that pixels with the same mark share certain visual attributes.
5. **High Level Pre-processing:** [27]In this progression the info is for the most part an informational collection containing a particular question. This depends on the highlights that depict the district.

For instance, in a procedure to recognize ailments, the contribution to this progression is the highlights that best fit on the malady order. Related to this progression is the design acknowledgment that comprises in the characterization of information, formed by designs. The techniques to perform design acknowledgment are separated in two fundamental gatherings, administered taking in where we know from the beginning what are the classifications of the information tests. The other gathering

is the inverse, comparing to the unsupervised learning, for this situation the primary objective is to separate in, at least one classifications the information.

Literature Survey

[28] Identification of the Root waterway length is a noteworthy worry in the dentistry around the world, which as of now looks for the manual estimation keeping in mind the end goal to identify the estimation of the teeth. Force inhomogeneity regularly is a noteworthy issue in dental x-beams which causes extensive troubles in division. For better PC helped finding in dentistry, having an exact tooth division is a basic errand, as the sores and provocative injuries by and large happen around tooth root zones and these regions in radiographs are by and large subject to clamor, poor difference, and exceptionally uneven light. This paper displays a powerful division technique utilizing a combinational approach of Local Gaussian Distribution fitting vitality alongside level sets. Here the nearby forces of pictures are characterized by Gaussian circulations which are joined with the level set capacity for precise divisions of teeth shape. The exploratory outcomes demonstrate that division accomplishes the less number of cycles making it computationally quick and work continuously circumstance.

[29] Teeth division for periapical radiographs is a standout amongst the most basic undertakings for successful periapical injury or periodontitis discovery, as the two kinds of peculiarities more often than not happen around tooth limits and dental radiographs are frequently subject to clamor, low differentiation, and uneven light. In this paper, we propose a viable plan to section every tooth in periodical radiographs. The strategy comprises of four phases: picture improvement utilizing versatile power law change, neighbourhood peculiarity examination utilizing Holder type, tooth acknowledgment utilizing Otsu's thresholding and associated segment investigation, and tooth outline utilizing snake limit following and morphological activities. Exploratory consequences of 28 periapical radiographs containing 106 teeth altogether and 75 helpful for dental examination exhibit that 105 teeth are effectively separated and fragmented, and the general mean division precision of every one of the 75 valuable teeth as far as (TP, FP) is (0.8959, 0.0093) with standard deviation (0.0737, 0.0096), individually.

[2] Bitewing radiograph is the fundamental reference for diagnosis of proximal and repetitive caries. There is no product for gathering and breaking down radiologists' sentiment in the field of caries location on advanced bitewing radiograph (DBR). The fundamental point of this investigation is to present the primary windows application that could be utilized for checking caries on DBR. This product is called Dental Caries Marking Software (DCMS). The second point is to make the principal DBR caries dataset to be utilized for future programming development extends in the field of programmed caries recognition; additionally assembling and recording the differences and investigates in regards to DCMS. DCMS has been composed and actualized by the specialists of this examination. This product is isolated into two sections. The initial segment is DCMS essayist that is utilized for social affair the client's conclusion and the second part is DCMS analyzer that is utilized for perusing and dissecting the client's sentiment document. Eight radiologists with various encounters utilized DCMS for checking dental caries on 200 DBR, 50 of which were rehashed twice to assess the precision of every radiologist. A sum of 3833 focuses was set apart by 8 clients on 150 non repetitive DBR. Just 35 focuses were stamped comparably by 8 clients; as it were, 8 clients completely concurred with 4% of the caries focuses. As per 50 monotonous DBR, the most extreme precision of clients was 69% and the base was half. There is critical open deliberation over the diagnosis of caries on DBR; accordingly, to unify the radiologist's assessments, the requirement for intelligent caries location programming is evident. DCMS is helpful programming for social event

caries information. Besides, the utilization of customary show screen impactsly affects precise diagnosis of caries on DBR.

[1] In the UK, the acknowledged radiographic method to help the clinical recognition of dental caries in back teeth is the bitewing radiograph. In any case it has been accounted for that all encompassing radiography (OPT-orthopantomogram) is regularly being utilized exclusively for the recognition of caries, as a rule notwithstanding bitewings, despite the fact that this changes extensively between practitioners. Although choice criteria delivered by the Faculty of General Dental Practitioners⁴ prohibit the utilization of OPT for this reason, there is still worry that the criteria have not been broadly received and that the quantity of OPTs taken keeps on ascending at an expansive cost to the NHS and the public. A driver behind this might be the need to recover costs spent on costly all encompassing radiography apparatus. The audit meant to contrast bitewings with OPT for the location of dental caries, especially regarding exactness, by looking at (an) OPT and bitewings independently to an appropriate reference standard and contrasting bitewings with bitewings + OPT to a reasonable reference standard. Despite the fact that was thought to be the most applicable correlation, no investigations were found for this examination.

[14] Tooth isolation is an essential advance for both computer-aided dental diagnosis and programmed dental recognizable proof frameworks, since it will specifically influence the exactness of highlight extraction and, in this manner, the last after effects of the two sorts of frameworks. This paper introduces a viable and completely programmed tooth seclusion technique for dental X-ray pictures, which contains up- per-lower jaw division, single tooth disengagement, over-segmentation check, and under-segmentation location. The up- per-lower jaw partition component depends on a gray-scale fundamental projection to keep away from conceivable data misfortune and consolidates with the point change in accordance with handle skewed pictures. In a solitary tooth disengagement, a versatile windowing plan for finding hole valleys is proposed to enhance the exactness. In over-segmentation, an isolation-curve check plot is proposed to evacuate inordinate bends; and in under-segmentation, a missing-teeth location conspire is proposed. The test comes about exhibit that our technique accomplishes the exactness rates of 95.63% and 98.71% for the upper and lower jaw pictures, separately, from the test database of 60 bitewing dental radiographs, and performs better for pictures with extreme teeth impediment, over the top dental works, and uneven brightening than that of Nomir and Abdel-Mottaleb's strategy. The technique without upper-lower jaw division step likewise functions admirably for all encompassing and periodical pictures.

[15] The motivation behind Forensic Dentistry is to distinguish the people in light of their Dental records. In this paper, a model for Dental CT picture shape extraction method is displayed. The principle objective of this approach is to make utilization of the consequence of this procedure as an underlying advance in a mechanized Dental ID framework. The proposed calculation comprises of three phases. The principal arrange is pre-processing. The second one includes the indispensable projection technique for parcelling the upper; bring down jaw and individual tooth independently. The third stage is applying associated segment naming to the apportioned outcome to remove the shape. Trial comes about demonstrate that this calculation accomplishes vigorous, high precision and requires less calculation time.

[16] In indicative imaging; human recognition is the most conspicuous, yet minimum contemplated, wellspring of mistake. A superior comprehension of picture recognition will enhance indicative execution. This investigation centers around the view of coarseness of trabecular examples on dental radiographs. Examination of human vision with machine vision should yield learning on

human recognition. In an examination on recognizing osteoporotic patients, dental radiographs were produced using 505 post-menopausal ladies matured 45– 70 years. Intra-oral radiographs of the lower and upper jaws were made. Five eyewitnesses reviewed the trabecular example as thick, meagre or blended. The five gradings were consolidated into a solitary arrived at the midpoint of spectator score per jaw. The radiographs were filtered and a district of intrigue (ROI) was demonstrated on each. The ROIs were prepared with picture investigation programming estimating 25 picture highlights. Pearson connection and numerous straight relapse were utilized to contrast the found the middle value of eyewitness score and the picture highlights. Picture highlights corresponded fundamentally with the onlooker judgment for the two jaws. The most grounded connection was found for the normal dim an incentive in the ROI. Different highlights, depicting those osteoporotic patients have less however greater marrow spaces than controls, associated less with the meager condition of the trabecular example than a somewhat unrefined measure for structure, for example, the normal dim esteem. Human impression of the meager condition of trabecular examples is constructing more in light of normal dark estimations of the ROI than on geometric subtle elements inside the ROI.

[30] Dental radiography assumes an essential part in clinical diagnosis, treatment and surgery. Lately, endeavors have been made on creating modernized dental X-beam picture examination frameworks for clinical us-ages. A novel system for target assessment of programmed dental radiography examination calculations has been built up under the protection of the IEEE International Symposium on Biomedical Imaging 2015 Bitewing Radiography Caries Detection Challenge and Cephalometric X-beam Image Analysis Chal-lenge. In this article, we display the datasets, techniques and aftereffects of the test and set out the standards for future employments of this benchmark. The principle commitments of the test incorporate the cre-ation of the dental life systems information storehouse of bitewing radiographs, the formation of the anatomical anomaly classification information vault of cephalometric radiographs, and the meaning of target quantitative assessment for examination and positioning of the calculations. With this benchmark, seven programmed techniques for examining cephalometric X-beam picture and two programmed strategies for identifying bitewing radiography caries have been thought about, and point by point quantitative assessment comes about are pre-sented in this paper. In view of the quantitative assessment comes about, we trust programmed dental radio-graphy investigation is as yet a testing and unsolved issue. The datasets and the assessment programming will be made accessible to the examination group, additionally reassuring future improvements in this field.

[31] The presentation of computerized radiographs giving different potential outcomes of controlling the radiographic picture and enabling the picture to be effortlessly gotten, put away and transmitted comprised in a critical progress in the region of imaging diagnosis was However, ponders found in the writing are disparate in connection to the nature of the pictures when looking at advanced frameworks and traditional film radiographs. To contrast advanced pictures with traditional film radiography in the diagnosis of proximal caries. Fifty-one molars and 24 premolars were contemplated and separated in gatherings of three teeth. They were settled in silicone and radiographed utilizing InSight film (Kodak) and the advanced frameworks Digora (Soredex), DenOptix (Gendex) and CygnusRay MPS (Progeny). Twenty-five ra-diographs were acquired in every methodology and four proximal surfaces were investigated in every radiograph. Radiographs were deciphered independently by one spectator at three unique sessions for each imaging methodology. Caries sores were grouped by their profundity: (0) truant; (1) confined to polish; (2) coming to the dentino-lacquer intersection; and (3) achieving the dentin. The teeth were segmented and ground so as to get the best quality level and were analyzed histologi-cally by stereomicroscopy. The Kendall

test was utilized and demonstrated a decent intra-onlooker assention among the three assessments actualized. The affectability, specificity, positive prescient esteem (PPV) and negative prescient esteem (NPV) were altogether figured, and there were no huge contrasts saw among the four imaging modalities contemplated (ANOVA, $p \leq 0.05$). Also, the ROC bend was resolved for every methodology and no factually noteworthy contrasts were watched when looking at the zones under the ROC bend at the 5% level of noteworthiness. The outcomes show that the indicative precision of advanced pictures is like that of ordinary film radiography in the recognition of proximal caries.

Research Gap

The existing literature describes the mechanism of identification of abnormalities within the image dataset fetched online. The pre-processing mechanism described in the existing literature focused on particular problem or noise and in case of distinct noise appear within the image set then noise handling cannot be accomplished. In order to tackle the issue Adaptive median filtering can be used in future. The PSNR and MSE are also not optimized. The future work could be to enhance PSNR and to reduce MSE of image presented for analysis.

Problem Definition

The existing approach in this paper is based on pre-processing and cavity detection where pre-processing or enhancement part is achieved using median filtering followed by edge map calculation and thresholding. But median filter cannot handle the noise properly so in our research paper we are using Gaussian Filter.

Methodology

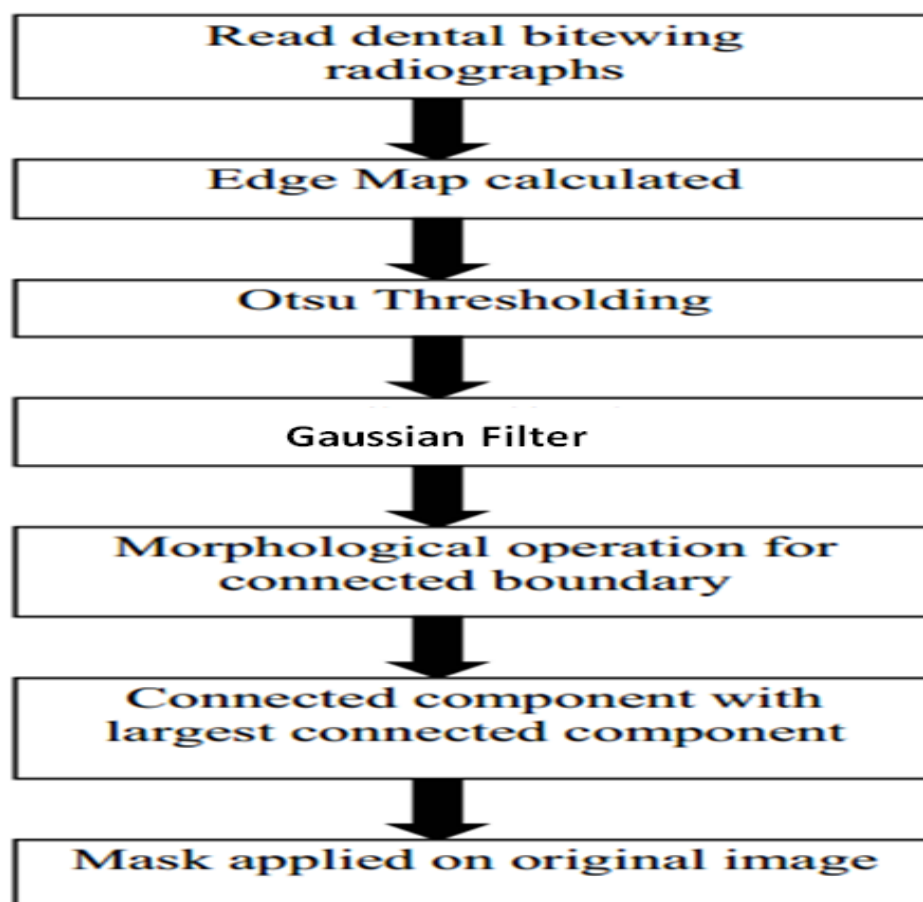

Algorithm

1. Read the image from online source using Imread.
I= imread(image);
2. Calculate edge map
Map=emap(image);
3. Apply otsu method for segmentation
I1=ptsu(image);
4. Apply gaussian filter for noise handling and display the features accurately.
5. Identify boundary of the region by applying morphological operation.
6. Apply the mask on original image.
7. Display the result in terms of accuracy.

Objectives

- ☉ Noise can be handled easily with Gaussian Filter.
- ☉ Extract the boundary of the lesion more accurately.
- ☉ It helps to determine the area of the caries which may help the dentist to assess the severity of the tooth decay.
- ☉ The image processing techniques helps to identify the caries that provide dentists with the precise results of the area affected by the caries.

Results

Firstly we load an abnormal image to identify the caries in that perform number of calculations to obtain its stages which are given below:

Edge map calculation- An edge is connected pixels that are lying on the boundary between two regions and differs only in pixel intensity. This is used to identify the object and signify discontinuities in image.

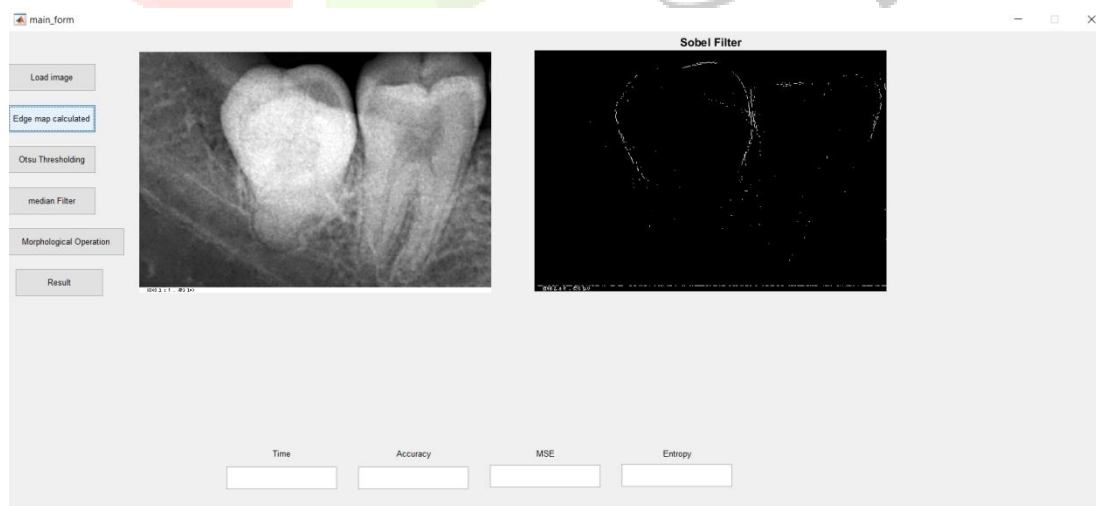

Otsu Thresholding- Thresholding is used to extract the object from its background by assigning an intensity value for each pixel to differentiate each pixel as object point or background point. Otsu threshold method is used minimize the within class variance of the threshold black and white pixels. This method operates directly on the gray level histogram so it's fast.

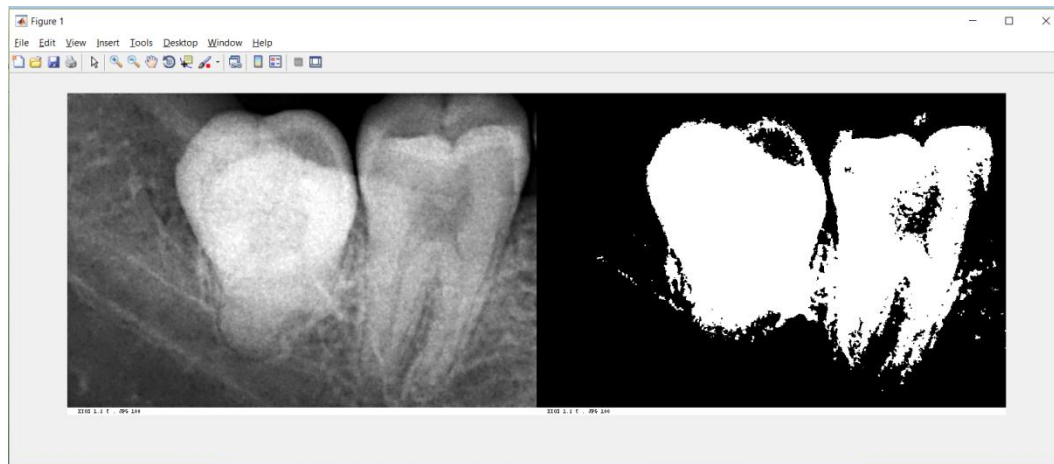

Median Filter- It is a nonlinear digital filtering technique which is used to remove noise from the image. It is a pre-processing step which is used to improve the result of image for later stages. This filter distinguishes out of range isolated noise from legitimate image features such edge and lines. It replaces a pixel by its median instead of average of the neighbouring pixels in order to remove noise.

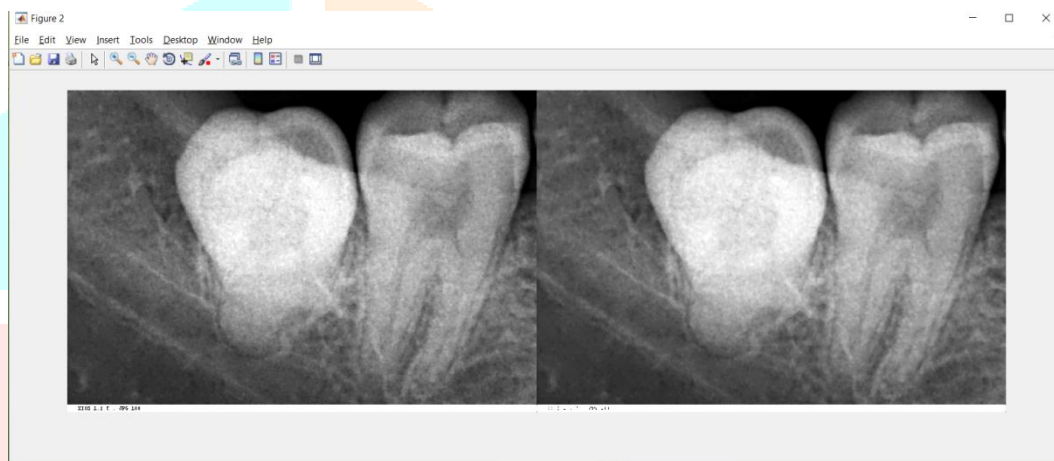

Morphological Operation- Morphology processes the images on the basis of shapes. It applies a structuring element to an input image to create an output image of the same size. In this operation the value of each pixel in the output image is based on the comparison between the input images with its neighbours. To construct a morphological operation we choose the size and shape of the neighbouring pixels.

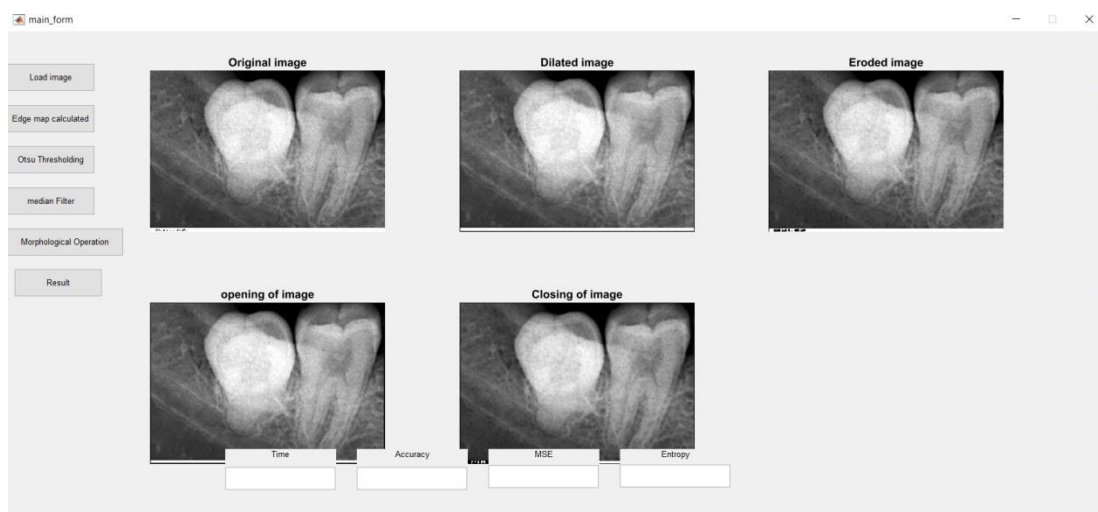

We obtain the results on following parameters which are given below on the basis of existing and proposed method

1. Time
2. Accuracy
3. MSE
4. Entropy

Time

Parameter	Existing	Proposed
Image 1	6.4572	4.30494
Image2	7.2341	4.9876
Image3	6.5345	3.9872
Image4	7.9874	4.5623

Accuracy

Parameter	Existing	Proposed
Image1	78.9876	99.0799
Image2	81.8976	98.9076
Image3	80.98765	99.1234
Image4	81.1145	98.9876

MSE(Mean square Error)

Parameter	Existing	Proposed
Image1	3.6723	0.920136
Image2	7.6543	1.9874
Image3	2.8761	0.2356
Image4	3.7623	1.7640

Entropy

Parameter	Existing	Proposed
Image1	10.8765	7.63011
Image2	14.23526	6.9834
Image3	10.5420	8.12378
Image4	13.832674	7.98555

Conclusion

Electronic programmed dental radiography examination frameworks for clinical utilize spare time and manual expenses and maintain a strategic distance from issues caused by intra and between eyewitness varieties e.g. because of weariness, push or diverse levels of understanding. Computerized frameworks are ending up more accessible to dental practice. However these frameworks need to give pictures whose analytic esteem is in any event com-story to the one of the regular film radio-graphs keeping in mind the end goal to supplant the pictures got with the radio-realistic movies. In our audit paper we contemplated if dental specialists could determine teeth to

have 95+% precision with the fundamental instruments of their eyes, tests and bitewing radio-diagrams, there would be no market interest for some other carries discovery advances. Currently accessible innovation and changes later on will upgrade exactness in recognition of caries enhancing the oral wellbeing of general society.

References

- [1] K. Taylor-weetman, "COMPARISON OF PANORAMIC AND BITEWING RADIOGRAPHY FOR THE DETECTION OF DENTAL CARIES : A SYSTEMATIC REVIEW OF DIAGNOSTIC TESTS .," no. June 2002.
- [2] H. Baseri, R. Rafeh, S. T. F, M. Houshyar, and L. Khojastepour, "Introducing a Dental Caries Marking Software and Evaluate Radiologists ' Disagreement in Caries Detection Using this Software," vol. 2, no. 1, pp. 10–17, 2015.
- [3] P. Ribeiro, "Caries Detection in Panoramic Dental X-ray Images Caries Detection in Panoramic Dental X-ray Images," no. August, 2009.
- [4] D. T. Zero, M. Fontana, M. Ando, and S. Bayne, "The biology, prevention, diagnosis and treatment of dental caries," vol. 140, no. September, pp. 25–34, 2009.
- [5] A. J. Solanki, "ISEF Based Identification of RCT / Filling in Dental Caries of Decayed Tooth," no. 7, pp. 149–162, 2013.
- [6] P. E. Petersen, R. J. Baez, and M. A. Lennon, "Advances in Dental Research Community-oriented Administration of Fluoride for the Prevention of Dental Caries : A Summary of the Current Situation in Asia," 2012.
- [7] S. Needs and A. Programme, "Dental Caries in Children Dental Caries in Children."
- [8] B. Radiography, "Comparison of Visual Examination , Bite-wing Radiography , and Fiberoptic Transillumination on Caries Detection," vol. 7, no. August, pp. 77–81, 2017.
- [9] I. A. Pretty, "Caries detection and diagnosis : Novel technologies," vol. 34, pp. 727–739, 2006.
- [10] I. A. Pretty, "A Closer Look at Diagnosis in Clinical Dental Practice : Part 5 . Emerging Technologies."
- [11] F. Shakibaie, R. George, and L. J. Walsh, "Applications of Laser induced Fluorescence in Dentistry," vol. 3, no. 3, pp. 38–44, 2011.
- [12] M. Naebi, E. Saberi, S. R. Fakour, A. Naebi, S. H. Tabatabaei, S. A. Moghadam, E. Bozorgmehr, N. D. Behnam, and H. Azimi, "Detection of Carious Lesions and Restorations Using Particle Swarm Optimization Algorithm," vol. 2016, 2016.
- [13] G. D. Koutsouri, E. Berdouses, E. E. Tripoliti, C. Oulis, D. I. Fotiadis, and S. Member, "Detection of occlusal caries based on digital image processing," pp. 1–4, 2013.
- [14] P. L. Lin, P. W. Huang, Y. S. Cho, and C. H. Kuo, "An automatic and effective tooth isolation method for dental radiographs," vol. 21, no. 1, pp. 126–136, 2013.
- [15] "An Effective Shape Extraction Algorithm for Dental Radiographs using Contour Information," vol. 8491, pp. 311–316, 2011.
- [16] W. G. M. Geraets, C. Lindh, and H. Verheij, "Sparseness of the trabecular pattern on dental radiographs : visual assessment compared with semi-automated measurements," vol. 85, no.

- August, pp. 455–460, 2012.
- [17] V. B. Kumar, "Dermatological Disease Detection Using Image Processing and Machine Learning," *IEEE*, pp. 88–93, 2016.
- [18] D. J. Cook, J. C. Augusto, and V. R. Jakkula, "Ambient intelligence : Technologies , applications , and opportunities," *Pervasive Mob. Comput.*, vol. 5, no. 4, pp. 277–298, 2009.
- [19] D. Selvaraj, "MRI BRAIN IMAGE SEGMENTATION TECHNIQUES - A REVIEW," vol. 4, no. 5, pp. 364–381, 2013.
- [20] S. D. Khirade and A. B. Patil, "Plant Disease Detection Using Image Processing," *2015 Int. Conf. Comput. Commun. Control Autom.*, pp. 768–771, 2015.
- [21] M. Raghav and S. Raheja, "IMAGE DENOISING TECHNIQUES : LITERATURE REVIEW," vol. 3, no. 5, 2014.
- [22] A. Singh, "Analysis of Image Noise Removal Methodologies for High Density Impulse Noise," *IEEE ACCESS*, vol. 3, no. 6, pp. 659–665, 2014.
- [23] N. Singla, "A Comparative Study of Noising And Denoising Technique In Image Processing," vol. 4, no. 3, pp. 38–42, 2016.
- [24] S. Hsu, C. Han, M. Wen, Y. Wu, S. Member, and K. Fan, "Extraction of Visual Facial Features for Health Management," pp. 1–11, 2014.
- [25] J. C. Kavitha and A. Suruliandi, "Texture and color feature extraction for classification of melanoma using SVM," *2016 Int. Conf. Comput. Technol. Intell. Data Eng. ICCTIDE 2016*, 2016.
- [26] I. Țăranu, "Data mining in healthcare: decision making and precision," *Database Syst. J.*, vol. 5, no. 4, pp. 33–40, 2015.
- [27] B. A. Miah, "Detection of Lung Cancer from CT Image Using Image Processing and Neural Network," no. May, pp. 21–23, 2015.
- [28] P. Pandey, A. Bhan, M. K. Dutta, and C. M. Travieso, "Automatic Image Processing Based Dental Image Analysis Using Automatic Gaussian Fitting Energy and Level Sets," *IEEE ACCESS*, 2017.
- [29] P. L. Lin, P. Y. Huang, P. W. Huang, H. C. Hsu, and C. C. Chen, "Teeth segmentation of dental periapical radiographs based on local singularity analysis," *Comput. Methods Programs Biomed.*, pp. 1–13, 2013.
- [30] S. Chang, M. Siao, T. Lai, B. Ibragimov, and T. Vrtovec, "A benchmark for comparison of dental radiography analysis," vol. 31, pp. 63–76, 2016.
- [31] M. I. Rockenbach, E. B. Veeck, and N. Pereira, "Detection of proximal caries in conventional and digital radiographs : an in vitro study," vol. 10, no. 4, pp. 115–120, 2008.